GENERAL ARTICLE

Central corneal thickness changes following manual small incision cataract surgery versus phacoemulsification for white cataract

Kongsap Pipat Department of Ophthalmology, Prapokklao Hospital, Thailand

Correspondence to: Pipat Kongsap, MD,

Department of Ophthalmology, Prapokklao Hospital, Meuang, Chanthuri 22000, Thailand, Phone: 663-9319666 ext 1450, or 666-3539—8795, Fax: 663-932-4861, E-mail: pkongsap@gmail.com

Accepted: January 25th, 2019

Abstract

Aim: To assess the central corneal thickness (CCT) and endothelial cell loss after manual small-incision cataract surgery and phacoemulsification in patients with white cataract.

Material and methods: This is a comparative, prospective, non-randomized study on 42 patients with white cataract, who underwent cataract surgery. The patients were divided into manual small-incision cataract surgery (21 eyes, MSICS group) and phacoemulsification cataract surgery group (21 eyes, phaco group). The endothelial cell density (ECD), central cornea thickness (CCT), and corrected distance visual acuity (CDVA) were evaluated at 1 day, 1 week, 4 weeks, and 3 months postoperatively. The results of 20 cases of nuclear sclerosis grade II-III (LOCS III) who underwent phacoemulsification by the same surgeon were also compared. Propensity scoring was used to adjust for confounding by selection bias.

Results: The CCT increased after surgery in both groups. The thickness was greater in the phaco group on first day postoperatively (73 μ increase in MSICS group and 138 μ in phaco group, p=0.008) and it returned to preoperative levels 1 month postoperatively. The endothelial cell loss was lower in the MSICS group at 3 months postoperatively (11.8% in MSICS group and 15.8% in phaco group, p=0.111). The CDVA was not different in both groups at 1 week and 4 weeks postoperatively (p>0.05).

Conclusions: Manual small-incision cataract surgery for white cataract provided less central corneal thickness changes compared to conventional phacoemulsification. **Keywords**: manual small incision cataract surgery, white cataract, phacoemulsification, central corneal thickness, endothelial cell loss

Abbreviations: CCT = central corneal thickness; ECD = endothelial cell density; CDVA = corrected distance visual acuity; APT = absolute phacoemulsification time; EPT = effective phacoemulsification time; MSICS = Manual small-incision cataract surgery in white cataract; Phaco II = Phacoemulsification in white cataract; Phaco I = phacoemulsification in NS 2 + Cataract; Phaco = Phacoemulsification in white cataract; APACRS = Asia-Pacific Association of Cataract and Refractive Surgeons

Introduction

Cataract is one of the most common causes of blindness on all continents **[1-7]**. Various surgical treatments are available to help patients recover from the disease. Phacoemulsification provides better visual outcomes and risks fewer complications than ECCE **[8-11]**. However, surgery is difficult on a cataract that has become hypermature and cloudy (a white cataract) and

is likely to cause postoperative complications, such as posterior capsule rupture **[12-13]** or corneal edema **[13,14]**. A comparative study of manual small-incision cataract surgery (MSICS) and phacoemulsification in 108 cataract patients found a 9-micron increase in corneal thickness in patients receiving MSICS and a 70-micron increase in corneal thickness in patients receiving phacoemulsification **[15]**. However, there are no published studies comparing these two methods for white cataract surgery.

The objective of this study was to compare central corneal thickness and endothelial cell loss resulting from hypermature cataract surgery using MSICS versus phacoemulsification.

Material and Methods

The research design used in this study was a non-randomized clinical trial. The study was

approved by the ethics committees of Prapokklao Hospital.

Population: Cataract patients who underwent surgery in the ophthalmology division of Prapokklao Hospital between May 2016 and March 2017.

Participants: White cataract patients who received treatment by means of manual small incision cataract surgery or phacoemulsification (**Fig. 1**), selected based on the following inclusion and exclusion criteria:

Inclusion criteria

White cataract patients with no zonular dialysis.

Exclusion criteria

- Cataract patients with concurrent diseases, such as glaucoma, retinal detachment, or diabetic retinopathy.
- Cataract patients with a cataract attributed to an accident.

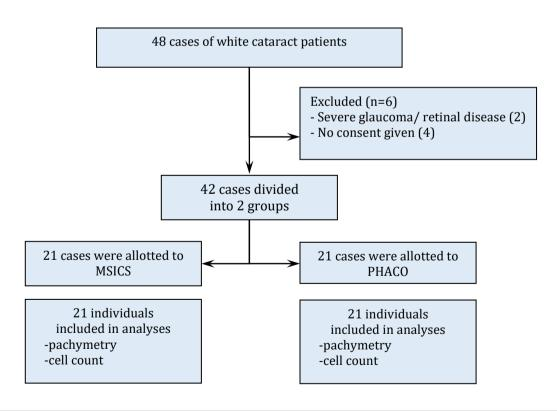

Fig. 1 Flow diagram of study design

Sample size calculation

A comparison by Jain [15] of MSICS versus phacoemulsification in patients with moderate

cataract hardness (nuclear sclerosis 2+) showed an average corneal thickness of 541 ± 39 microns in patients who had undergone MSICS and 581 ± 60 microns in patients who had undergone phacoemulsification at a significant level of 0.05 (two-ways) and a statistical power of 80%. The samples were derived from 20 cataract patients in each group. The present research similarly examined standards of cataract surgery (nuclear sclerosis 2+) performed by the same surgeon on 20 patients, using these patients as a control group to evaluate surgical performance.

Sampling methods

Voluntary patients participating in the program received an explanation from a physician and signed a consent form to participate in the program. The patients underwent cataract surgery by means of manual incision cataract surgery small or phacoemulsification alternatelv without randomization (Fig. 1). The doctors collected patient and surgery details, such as age, gender, cataract hardness, and preoperative eyesight level, which were permitted to vary among patients in either group. A propensity score was used to estimate the likelihood or the probability of being assigned to each treatment arm.

Surgical methods

- Patients in both groups received an anesthetic (retrobulbar anesthesia).
 MSICS was performed using the modified Blumenthal technique. A scleral tunnel incision was made, capsulorhexis was performed, and viscoelastic material was injected into the anterior chamber. The lens was extracted and an intraocular lens was implanted in the capsular bag.
- Phacoemulsification was performed using Stellaris (Bausch & Lomb). A clear corneal incision was made and capsulorhexis was performed. The lens was emulsified and then replaced with an intraocular lens.

Postoperative care

Both groups of patients received the same postoperative care according to existing standards. After surgery, they received Dexoph eye drops and returned for follow-up checks after 1 day, 7 days, 1 month, and 3 months.

Observation and assessment

The following patient data were collected: age, gender, visual acuity, corneal thickness, endothelial cell count, and intraoperative and postoperative complications. Data were collected using the following parameters and techniques:

- Data on phacoemulsification were collected using the parameters of ultrasound power, absolute phacoemulsification time (APT), and effective phacoemulsification time (EPT);
- Surgery time measured the amount of time from the beginning of the surgery until the removal of the speculum;
- Corneal thickness was measured using a pachymeter (micron) on the 1st, 7th day and 1 month after surgery;
- Endothelial cell loss was measured using a specular microscope 1 month and 3 months prior to the day of surgery;
- Complications included posterior capsule rupture, vitreous loss, hyphema, iritis, lens drop, increased IOP, corneal edema, etc.

Data Analysis

Data analysis was conducted using a statistical program. A p-value less than 0.05 indicated statistical significance. Corneal thickness and endothelial cell loss were compared using a t-test and visual acuity and complications were compared using the Fisher Exact test.

Results

The study included 42 participants, 21 of whom underwent MSICS and 21 phaco. The average age of the patients was 68 years (ranging from 40–83 years). Fifteen patients were males (35.7%). Patients' general data, such as age, gender, and preoperative visual acuity were not significantly different (**Table 1**).

Romanian Journal of Ophthalmology 2019; 63(1): 61-67

Patient	MSICS		Phaco II			
characteristics	(n= 21)		(n=21)			
	n	%	n	%	p-value	
Gender						
Male	7	44.6	8	53.3		
Female	14	48.2	13	51.8	0.747	
Age (year)	-					
Mean ± sd	62.3 ±4.0		68.6 ±1.9		0.083	
Pre-op VA <6/ 60	21	100	21	100		
Laterality (R)	11	47.8	12	52.2	1.000	
Duration of Sx (min) Mean+-SD	13.2 ±0.6		16.5 ±2.3		0.086	
Nuclear opacity						
NS ≤ 3+	16	72.6	13	61.9	0.202	
NS 4+	5	23.8	8	38.1		

Table 1. Patient baseline characteristics

The data in **Table 2** represent the surgeon's standard performance when conducting phacoemulsification on cataract patients with moderately hardened lenses. The surgeon spent 9.9 minutes performing the phaco surgery. The ultrasound power was 24.4%. The

absolute phacoemulsification time (APT) was 50.4 seconds and the effective phacoemulsification time (EPT) was 12.2 seconds. By 1 day after the surgery, the cornea thickened by an average of 67 microns, and after 3 months, endothelial cell loss averaged 8.4%.

Table 2. Comparative clinical outcomes of phacoemulsification in normal cataract and white cataract by the same surgeon

	Phaco I (N=20)	Phaco (N=21)	p-value			
Mean age	68.4 ± 2.24	68.6 ± 1.93	0.94			
Female sex, n (%)	7 (35.0)	13 (61.9)	0.085			
Operation time (Min)	9.9 ± 0.36	16.5 ± 12.3	0.009			
Mean US power	24.5 ± 0.94	30.1 ± 1.5	0.004			
Mean APT(s) ± SD	50.4 ± 3.35	95.9 ± 13.6	0.006			
Mean EPT(s) ± SD	12.2 ± 1.1	37.7 ± 5.7	0.0007			
CCT Increase (µ)	67.4 ± 72.7	138.0 ± 103.1	0.018			
Cell loss (%)	8.4 ± 8.1	15.8 ± 8.4	0.024			
Postop VA > 6/ 18	19 (95%)	19 (90.5%)	1.00			
Phaco I = phacoemulsification in NS 2 + Cataract;						

Phaco = Phacoemulsification in white cataract.

Most MSICS and phaco patients had visual acuity worse than 3/ 200 to HM. The group who underwent MSICS averaged 13.2 minutes for the surgery. The first day after the surgery, the cornea, initially 531 microns thick, rose to 603 microns (an average increase of 73 microns); thickness returned to normal 1 month after the surgery. Endothelial cell loss 3 months post operation was at approximately 11.8% (**Table 3**, **Fig. 2**).

Romanian Journal	of Ophthalmology	2019; 63(1): 61-67
-------------------------	------------------	--------------------

Clinical outcomes	MSICS		Phaco			
	(n = 21)		(n =)			
	Х	SD	Х	SD	p-value	
ССТ						
PRE	531.6	40.1	544.2	45.0	0.342	
1 D	603.0	77.6	682.2	104.3	0.008	
1 WK	537.5	46.4	562.5	42.0	0.076	
1 mo	528.9	41.2	542.9	44.3	0.299	
CELL						
PRE						
1 mo	2540.2	218.4	2486.6	218.5	0.495	
3 mo	2314.9	215.3	2214.1	347.6	0.265	
	2239.4	232.5	2058.3	315.0	0.060	
Cell loss (%)						
	11.8	6.4	15.8	8.4	0.111	

. . **0** 01· ·

MSICS = *Manual small-incision cataract surgery in white cataract* Phaco II = Phacoemulsification in white cataract

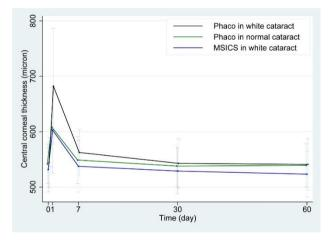

Fig. 2 Central corneal thickness changes

For the group who underwent phaco, the operation time averaged 15.8 minutes. The cornea was initially 544 microns thick. The first day after surgery, it increased to 682 microns (an average increase of 138 microns); thickness returned to normal 1 month after the surgery. Endothelial cell loss 3 months post operation was about 15.8%.

The group who underwent phaco had significantly higher corneal thickness than the group who underwent MSICS (p< 0.008). Three months after the surgery, however, MSICS patients' endothelial cell loss was 11.8%, while phaco patients' endothelial cell loss was 15.8%. an insignificant difference (p < 0.111).

Regarding postoperative visual acuity, the patients who underwent MSICS had visibility higher than 6/18 at 71.4% and the patients who underwent phaco had visibility higher than 6/18 at 85.7% (p=0.454). Three months after the surgery, the MSICS patients had visibility higher than 6/ 18 at 90.5% and phaco patients had visibility higher than 6/18 at 90.5% (p=1.000), as shown in Table 4.

Table 4. Postoperative visual acuity					
Postoperative visual acuity	MSICS		Phaco		
	(n = 21)		(n = 21)		
	n	%	n	%	p-value
Post VA 1 week					
< 6/ 60	1	4.8	0	0	0.454
6/ 60-6/ 18	5	23.8	3	14.3	
> 6/ 18	15	71.4	18	85.7	

Romanian Journal of Ophthalmology 2019; 63(1): 61-67

Post VA 4 week					
< 6/ 60	1	4.8	0	0	1.000
6/60-6/18	1	4.8	2	9.5	
> 6/ 18	19	90.5	19	90.5	

MSICS = Manual small-incision cataract surgery in white cataract Phaco = Phacoemulsification in white cataract

An intraoperative complication that occurred was a dropped nucleus in one patient from the group who underwent phaco; there were no occurrences of either posterior capsule rupture or dropped nucleus in the MSICS group.

Discussion

White cataract can be treated bv extracapsular cataract extraction, manual small incision cataract surgery, or phacoemulsification. The former surgery is currently not popular due to its large wound and long recovery time. As a result, MSICS and phaco have become more Capsulorhexis popular. is а challenging component of conducting white cataract surgery. However, with the development of a dyeing capsule [16-19], capsulorhexis has become easier. The difficulty level of the process for breaking the lens varies according to the hardness of the lens. If the lens is very hard, such as in a brown cataract, a lot of energy is required, and this can increase corneal thickness.

A comparative study of MSICS and phacoemulsification on 108 eves found that corneal thickness increased by 9 micrometers and 70 micrometers in the MSICS group and the phaco group, respectively [20]. In the current study, the researcher performed cataract surgery on patients with normal lenses. This was useful as a benchmark to compare surgical skills. The operation time was 9.9 minutes and corneal thickness increased by 67 microns the first day after surgery, indicating that the standard performance was not different from that of a professional ophthalmologist [15]. After white cataract surgery, the corneal thickness increased by 67 microns and 138 microns in the MSICS group and the phaco group, respectively. This was а statistically significant difference (p=0.008).

A comparative study of MSICS and phacoemulsification on moderately hard cataracts found a 5.33% increase in corneal thickness (a 28 micron increase) and cell loss at 6.32% in the MSICS group and a 10.4% increase in corneal thickness (a 53 micron increase) and cell loss at 8.2% in the phaco group [**15**]. In addition, the white cataract patients lost endothelial cells at 11.8% and 15.8% post operation in the MSICS group and the phaco group, respectively. Cell losses were higher than those found in other studies due to the different degrees of white cataract hardness, ranging from moderate to high at NS 4+ levels. In cases of very hard cataracts, higher ultrasound energy is necessary, which can also result in higher corneal cell loss.

The limitations in this study were: 1) The lack of randomization in sampling could have led to bias in sample selections; however, according to the propensity score used for calculations, there were no differences between the sample groups; 2) The sample groups were small.

In summary, the current study showed that white cataract surgery using phacoemulsification caused higher levels of corneal thickness and endothelial cell loss than manual small incision cataract surgery.

Acknowledgements

The authors thank Jayanton Patumanond, MD, PhD, for assistance with statistical analyses and www.onlineproofreadingservices.net for editing the manuscript.

Previous Presentation: Data from the analysis were previously presented in part at the 31st Asia-Pacific Association of Cataract and Refractive Surgeons (APACRS) Congress, 19-21 July 2018 Chiang Mai, Thailand.

Conflict of interest

None.

Thai clinical trial registry: TCTR20161129002.

References

- Keeffe JE, Casson RJ, Pesudovs K, Taylor HR, Cicinelli MV, Das A, Flaxman SR, Jonas JB, Kempen JH, Leasher J, Limburg H, Naidoo K, Silvester AJ, Stevens GA, Tahhan N, Wong TY, Resnikoff S, Bourne RRA. Prevalence and causes of vision loss in South-east Asia and Oceania in 2015: magnitude, temporal trends and projections. Br J Ophthalmol. 2018. pii: bjophthalmol-2018-311946. doi: 10.1136/bjophthalmol-2018-311946.
- Bastawrous A, Dean WH, Sherwin JC. Blindness and visual impairment due to age-related cataract in sub-Saharan Africa: a systematic review of recent population-based studies. Br J Ophthalmol. 2013; 97(10):1237-43. doi: 10.1136/bjophthalmol-2013-303135.
- Leasher JL, Braithwaite T, Furtado JM, Flaxman SR, Lansingh VC, Silva JC, Resnikoff S, Taylor HR, Bourne RRA. Vision Loss Expert Group of the Global Burden of Disease Study. Prevalence and causes of vision loss in Latin America and the Caribbean in 2015: magnitude, temporal trends and projections. Br J Ophthalmol. 2018. pii: bjophthalmol-2017-311746. doi: 10.1136/bjophthalmol-2017-311746.
- Kahloun R, Khairallah M, Resnikoff S, Cicinelli MV, Flaxman SR, Das A, Jonas JB, Keeffe JE, Kempen JH, Leasher J, Limburg H, Naidoo K, Pesudovs K, Silvester AJ, Tahhan N, Taylor HR, Wong TY, Bourne RRA. Prevalence and causes of vision loss in North Africa and Middle East in 2015: magnitude, temporal trends and projections. Br J Ophthalmol. 2018. pii: bjophthalmol-2018-312068. doi: 10.1136/bjophthalmol-2018-312068.
- Hussen MS, Gebreselassie KL, Seid MA, Belete GT. Visual outcome of cataract surgery at Gondar University Hospital Tertiary Eye Care and Training Center, North West Ethiopia. Clin Optom (Auckl). 2017; 9:19-23. doi: 10.2147/OPT0.S122953.
- Flaxman SR, Bourne RRA, Resnikoff S, Ackland P, Braithwaite T, Cicinelli MV, Das A, Jonas JB, Keeffe J, Kempen JH, Leasher J, Limburg H, Naidoo K, Pesudovs K, Silvester A, Stevens GA, Tahhan N, Wong TY, Taylor HR. Vision Loss Expert Group of the Global Burden of Disease Study. Global causes of blindness and distance vision impairment 1990-2020: a systematic review and meta-analysis. Lancet Glob Health. 2017; 5(12):e1221-e1234. doi: 10.1016/S2214-109X(17)30393-5.
- Zhang X, Li EY, Leung CK, Musch DC, Tang X, Zheng C, He M, Chang DF, Lam DS. Prevalence of visual impairment and outcomes of cataract surgery in Chaonan, South China. PLoS One. 2017; 12(8):e0180769. doi: 10.1371/journal.pone.0180769.
- 8. de Silva SR. Riaz Y. Evans IR. Phacoemulsification with chamber intraocular posterior lens versus extracapsular cataract extraction (ECCE) with posterior chamber intraocular lens for age-related cataract. Cochrane Database Syst Rev. 2014; (1):CD008812. doi: 10.1002/14651858.CD008812.pub2.
- 9. Thevi T, Reddy SC, Shantakumar C. Outcome of phacoemulsification and extracapsular cataract

extraction: A study in a district hospital in Malaysia. Malays Fam Physician. 2014; 9(2):41-7.

- Meeks LA, Blomquist PH, Sullivan BR. Outcomes of manual extracapsular versus phacoemulsification cataract extraction by beginner resident surgeons. J Cataract Refract Surg. 2013; 39(11):1698-701. doi: 10.1016/j.jcrs.2013.05.037.
- 11. Riaz Y, de Silva SR, Evans JR. Manual small incision cataract surgery (MSICS) with posterior chamber intraocular lens versus phacoemulsification with posterior chamber intraocular lens for age-related cataract. Cochrane Database Syst Rev. 2013; (10):CD008813. doi: 10.1002/14651858.CD008813.pub2.
- 12. Guigui B, Rohart C, Streho M, Fajnkuchen F, Chaine G. Phacoemulsification in eyes with white cataracts: results and complications. J Fr Ophtalmol. 2007; 30(9):909-13.
- 13. Venkatesh R, Tan CS, Sengupta S, Ravindran RD, Krishnan KT, Chang DF. Phacoemulsification versus manual small-incision cataract surgery for white cataract. J Cataract Refract Surg. 2010; 36(11):1849-54. doi: 10.1016/j.jcrs.2010.05.025.
- 14. Ilavska M, Kardos L. Phacoemulsification of mature and hard nuclear cataracts. Bratisl Lek Listy. 2010; 111(2):93-6.
- Jain K, Mallik KP, Gupta S. Corneal status following modified Blumenthal technique of manual small incision cataract surgery (MSICS) compared to phacoemulsification in treatment of grade III or more nuclear sclerosis-cohort study. Nepal J Ophthalmol. 2015; 7(1):47-51. doi: 10.3126/nepjoph.v7i1.13166.
- Gavris M, Popa D, Caraus C, Gusho E, Kantor E. Phacoemulsification in white cataract. Oftalmologia. 2004; 48:81-7.
- 17. Nagashima T, Yuda K, Hayashi T. Comparison of trypan blue and Brilliant Blue G for staining of the anterior lens capsule during cataract surgery: short-term results. Int Ophthalmol. 2017. doi: 10.1007/s10792-017-0779-9.
- Om Parkash R, Mahajan S, Om Parkash T. Modified 30 G needle trypan blue staining technique under air for a uniform and consistent anterior capsule staining. Clin Ophthalmol. 2017; 11:1651-1656. doi: 10.2147/OPTH.S147510.
- 19. Xiao Y, Wang YH, Fu ZY, Hong H. Staining the anterior capsule with indocyanine green or trypan blue for capsulorhexis in eyes with white cataract. Int Ophthalmol. 2004; 25(5-6):273-6.
- 20. Ruit S, Tabin G, Chang D et al. A prospective randomized clinical trial of phacoemulsification vs. manual sutureless small-incision extracapsular cataract surgery in Nepal. American Journal of Ophthalmology. 2007; 143:32-8.